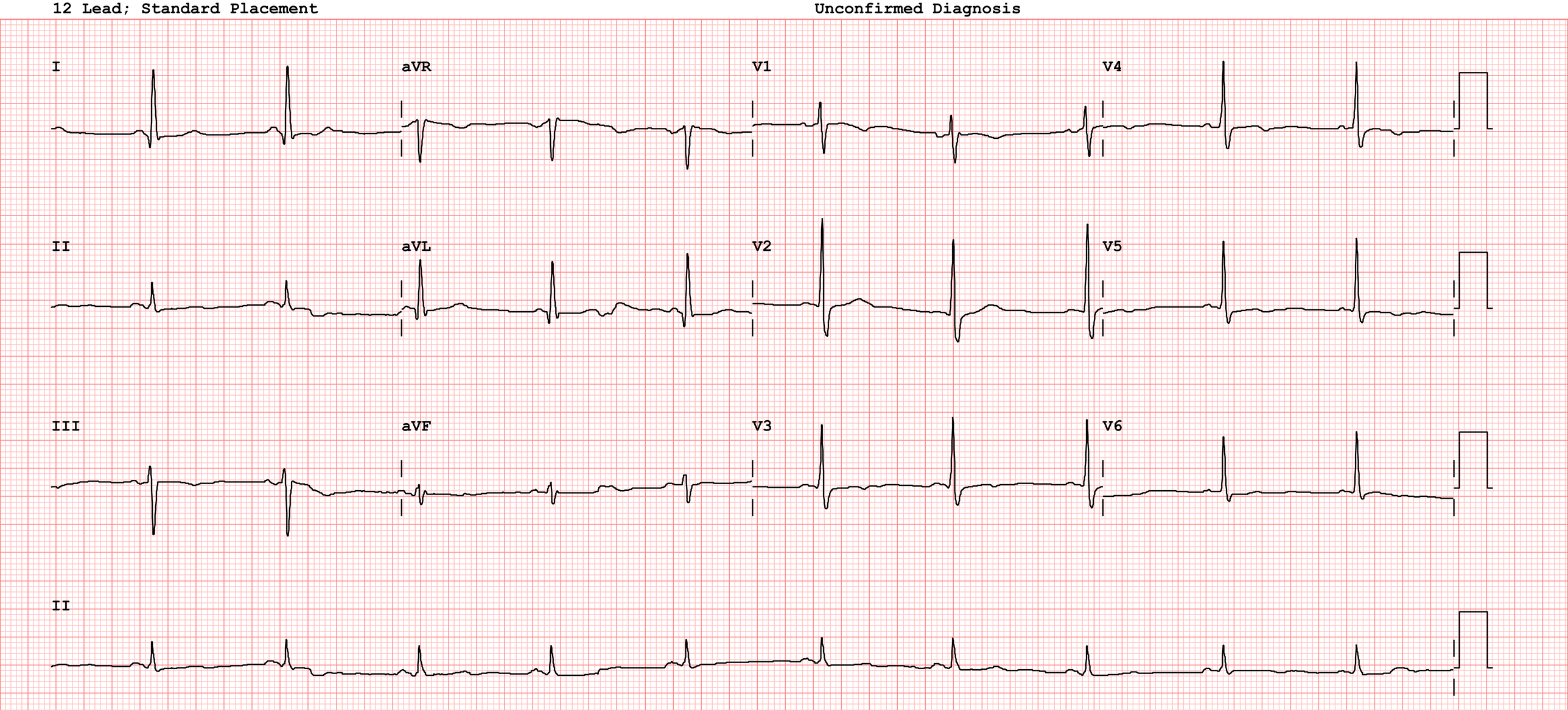
BALOJU VIRATMURTHY 28/09/2022 17:36:27

57 Years Male SRINIVASA HEART CENTRE,HNK,WGL.

Rate	63	. SINUS RHYTHM.....normal P axis, V-rate 50- 99
RR	952	. ABNORMAL R-WAVE PROGRESSION, EARLY TRANSITION.....QRS area>0 in V2
PR	129	. BORDERLINE T ABNORMALITIES, DIFFUSE LEADS.....T flat/neg
QRSD	99	. BASELINE WANDER IN LEAD(S) V6
QT	402	
QTcB	412	
QTcF	409	
--AXIS--		
P	28	
QRS	-4	
T	-26	

- BORDERLINE ECG -

12 Lead; Standard Placement Unconfirmed Diagnosis



Device: Speed: 25 mm/sec Limb: 10 mm/mV Chest: 10.0 mm/mV F 60~ 0.15-150 Hz 100B CL P?